Supplementary Material: Reproduction, Fertility and Development, 2013, 25(3), 547–557.

Supplementary material

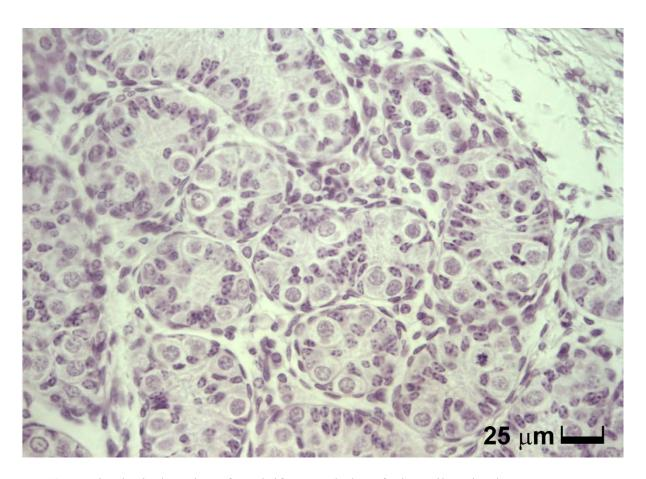

Fig. S1. Histological section of seminiferous tubules of a juvenile animal.